# ENCEPHALOPATHIC PATTERNS AND ICU EEG

Kevin Haas, MD, PhD

## **OVERVIEW**

- Spectrum of EEG Patterns in Encephalopathy
- Rhythmic and Periodic Discharges
- EEG Patterns in Cardiac Arrest
- EEG Patterns in Coma
- EEG in Brain Death

## **EEG BACKGROUND ACTIVITY**

- While often non-specific for etiology, EEG background activity provides a real-time window for monitoring changes in critically ill patients
- ACNS has developed a standardized terminology for describing background features
- Ongoing efforts are underway for developing a more standardized system for grading the severity of encephalopathy



### **EEG IN MILD ENCEPHALOPATHY**

 Continuous background with generally desynchronized normal amplitude intermixed faster and slower frequencies

• Slowing of posterior dominant rhythm ( $\geq$  7 Hz)

• Prominent theta or any delta during wakefulness

 $\vec{F}_{0}^{\dagger} - \vec{F}_{3}^{\dagger} - \vec{F}$ 

 Fp1 - File
 File

 Fp2 - F8
 F8 - T4

 F8 - T4
 T6 - O2

Desynchronized alpha and theta activity with intermixed delta activity as seen in mild encephalopathy

### **EEG IN MILD-MODERATE ENCEPHALOPATHY**

- Continuous background with mixed theta and delta frequencies predominating
- Posterior dominant rhythm present, but < 7 Hz
- Loss of normal faster activity (temporal theta/alpha, frontal beta)
- Reactive background
- Stage II sleep activity present

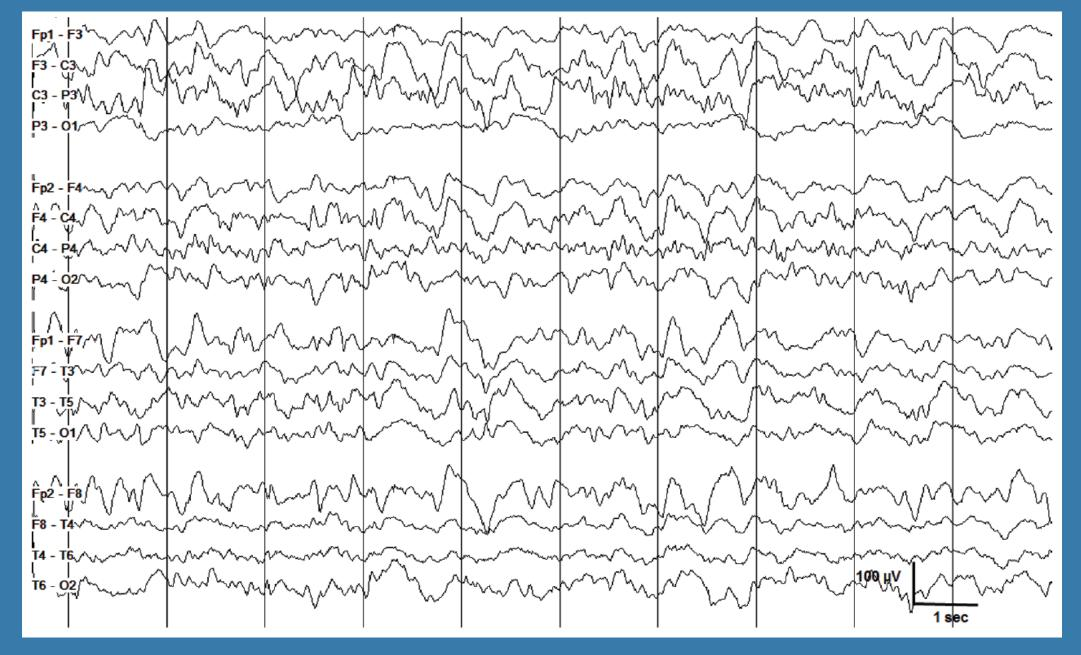

Generalized high-amplitude delta activity with intermixed alpha and theta activity as seen in mild to moderate encephalopathy

## **EEG REACTIVITY**

- Requires an intact reticular activating system and lemnisical thalamocortical connectivity
- Should be tested in continuous EEG at least once every 24 hours
- Graded stimuli given (start with auditory stimuli), if no response is elicited then progress to somatosensory then to noxious stimuli
- Any clear correlated change in cerebral activity on EEG in response to stimulation should be accepted
- Presence of activity is a positive prognostic sign and a marker of less severe encephalopathy

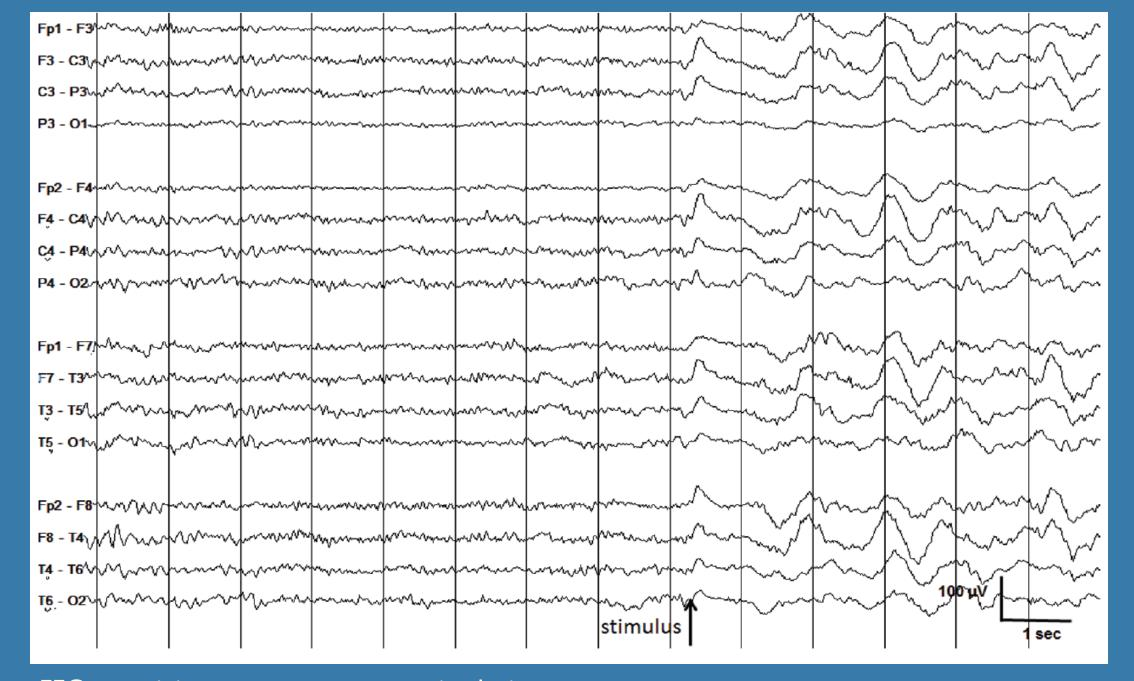

#### EEG reactivity to somatosensory stimulation

### **EEG IN MODERATE ENCEPHALOPATHY**

- Continuous or nearly continuous background
- 3-6 Hz delta and theta activity predominates
- Absent PDR
- Reactive background
- State changes present

Generalized mixture of theta and delta activity with some faster activity as seen in moderate encephalopathy

### **EEG IN MODERATE TO SEVERE ENCEPHALOPATHY**

- Periods of attenuation or suppression
- Delta frequencies predominate
- Absent PDR
- Unreactive background
- Some state changes present

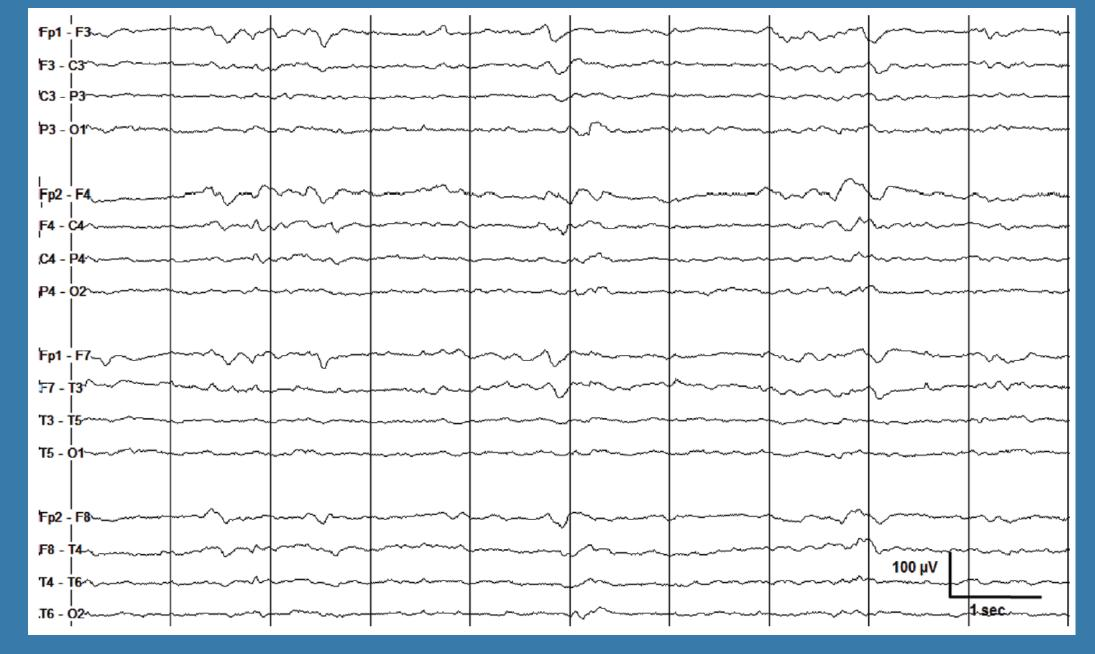

Low amplitude delta slowing intermixed with theta activity with periods of background attenuation consistent with mod-severe encephalopathy

### **EEG IN SEVERE ENCEPHALOPATHY**

- Discontinuous background, often burst suppression
- Absent PDR
- Unreactive background
- State changes absent

## **OVERVIEW**

- Spectrum of EEG Patterns in Encephalopathy
- Rhythmic and Periodic Discharges
- EEG Patterns in Cardiac Arrest
- EEG Patterns in Coma
- EEG in Brain Death

### American Clinical Neurophysiology Society's Standardized Critical Care EEG Terminology: 2012 version

L. J. Hirsch, S. M. LaRoche, N. Gaspard, E. Gerard, A. Svoronos, S. T. Hennan, R. Mani, H. Arif, N. Jette, Y. Minazad, J. F. Kerrigan, P. Vespa, S. Hantus, J. Claassen, G. B. Young, E. So, P. W. Kaplan, M. R. Nuwer, N. B. Fountain, and F. W. Drislane

J Clin. Neurophys, 2012, 2021

### American Clinical Neurophysiology Society's Standardized Critical Care EEG Terminology: 2012 version

L. J. Hirsch, S. M. LaRoche, N. Gaspard, E. Gerard, A. Svoronos, S. T. Hennan, R. Mani, H. Arif, N. Jette, Y. Minazad, J. F. Kerrigan, P. Vespa, S. Hantus, J. Claassen, G. B. Young, E. So, P. W. Kaplan, M. R. Nuwer, N. B. Fountain, and F. W. Drislane

### American Clinical Neurophysiology Society's Standardized Critical Care EEG Terminology: 2021 Version

Lawrence J. Hirsch<sup>\*</sup>, Michael W.K. Fong<sup>†</sup>, Markus Leitinger<sup>‡</sup>, Suzette M. LaRoche<sup>§</sup>, Sandor Beniczky<sup>II</sup>, Nicholas S. Abend<sup>¶</sup>, Jong Woo Lee<sup>#</sup>, Courtney J. Wusthoff<sup>\*\*</sup>, Cecil D. Hahn<sup>††</sup>, M. Brandon Westover<sup>‡‡</sup>, Elizabeth E. Gerard<sup>§§</sup>, Susan T. Herman<sup>III</sup>, Hiba Arif Haider<sup>§</sup>, Gamaleldin Osman<sup>III</sup>, Andres Rodriguez-Ruiz<sup>§</sup>, Carolina B. Maciel<sup>##</sup>, Emily J. Gilmore<sup>\*</sup>, Andres Fernandez<sup>\*\*\*</sup>, Eric S. Rosenthal<sup>†††</sup>, Jan Claassen<sup>‡‡‡</sup>, Aatif M. Husain<sup>§§§</sup>, Ji Yeoun Yoo<sup>IIII</sup>, Elson L. So<sup>IIII</sup>, Peter W. Kaplan<sup>###</sup>, Marc R. Nuwer<sup>\*\*\*\*</sup>, Michel van Putten<sup>††††</sup>, Raoul Sutter<sup>‡‡‡‡</sup>, Frank W. Drislane<sup>§§§§</sup>, Eugen Trinka<sup>‡</sup>, Nicolas Gaspard<sup>IIIIII</sup>

#### J Clin. Neurophys, 2012, 2021

### IMPORTANCE OF STANDARDIZED TERMINOLOGY FOR DESCRIBING EEG PATTERNS

 Leads to greater consistency in reporting and reduces unintended conclusions drawn from reports

Facilitates communication between physicians

• Allows for study of the importance of indeterminate EEG patterns (ictal-interictal continuum)

### **PERIODIC VS. RHYTHMIC**

 <u>Periodic</u>: discharges with a defined separation or interval in between which should vary by less than 50% between successive discharges

• <u>Rhythmic</u>: contiguous waveforms that occur without other intervening activity

• Six consecutive cycles are needed to apply these terms.



### **ACNS CRITICAL CARE EEG TERMINOLOGY**

Main Term #1		Main Term #2	Plus Modifier				
Generalized G Lateralized L		Periodic Discharges PD s	+ F	Superimposed <b>FAST</b> activity use with PDs or RDA only			
			+ R	Superimposed <b>RHYTHMIC</b> activity use with PDs only			
			+ FR	Use for PDs if both subtypes apply			
Bilateral		Rhythmic RDA	+ F	Superimposed <b>FAST</b> activity use with PDs or RDA only			
Independent Bl			+ S	Superimposed <b>SHARP</b> waves or Spikes use with RDA only			
			+ FS	Use for RDA if both subtypes apply			
Multifocal M		Spike-wave SW					

A pattern can qualify as rhythmic or periodic as long as it continues for at least 6 cycles (e.g. 1/s for 6 seconds, or 3/s for 2 seconds).

www.acns.org/practice/guidelines

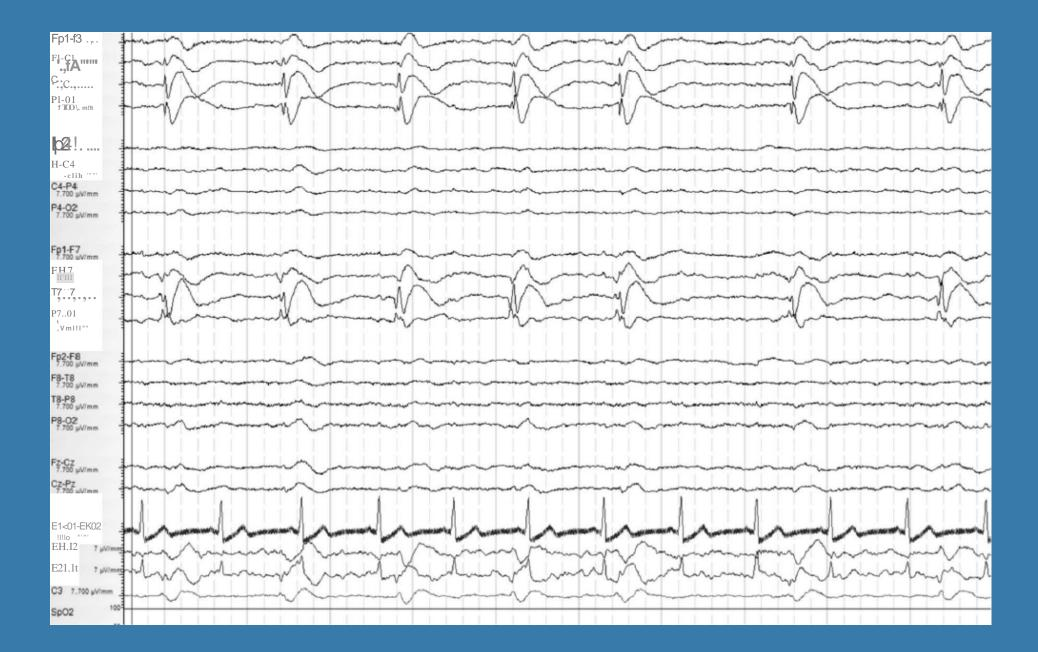

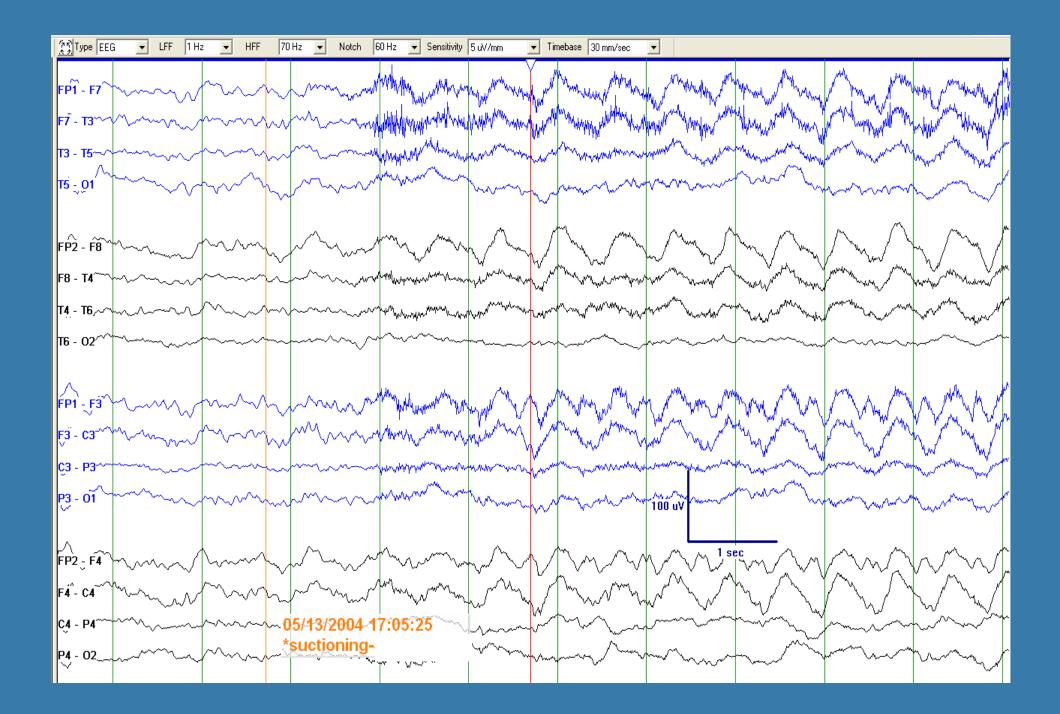

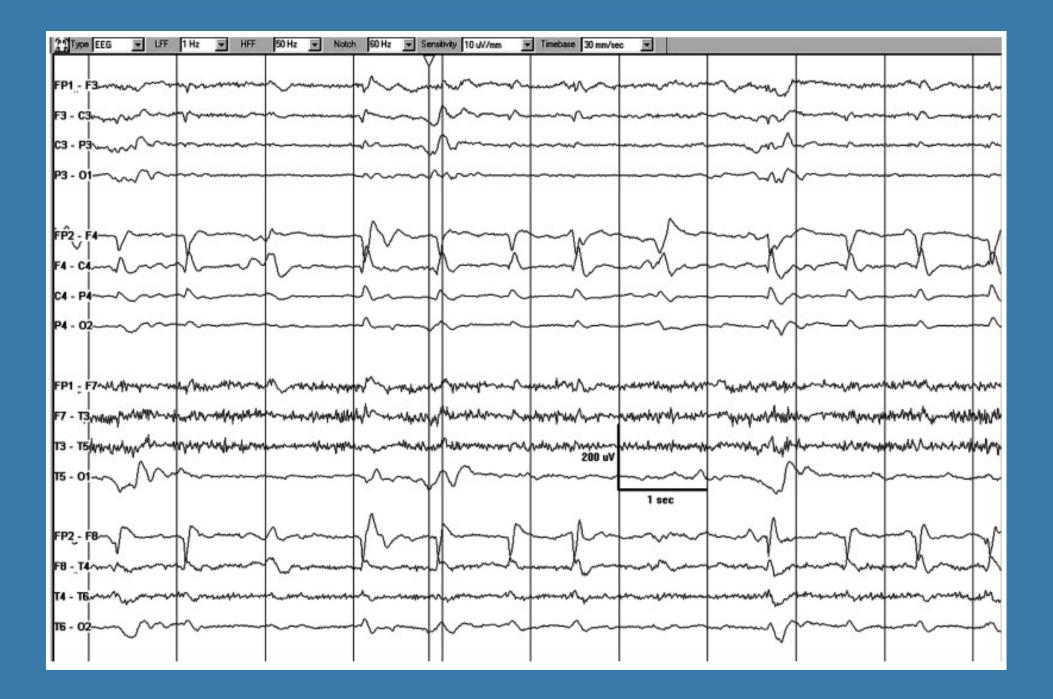

22 Type EEG EF 1Hz HFF HFF 70 Hz 💌 Notch 60 Hz 💌 Sensitivity 7 uV/mm Timebase 30 mm/sec Fp1 - F3 My man mon F3.- C3-C3 - P3 min M P3-01 AMON Wing Fp2 - F4.M F4 - C4 m C4 - P4 P4 - 02 Fp1 - F7~ my F7 - 13m MM 13-15 4 15 - 01\/ Fp2 - F8 F8 - T4w mm 14 - 161 15 - 024 Fz - Cz m son nm Cz - Pz-140 uV 1 sec EKG1 - EKG2~

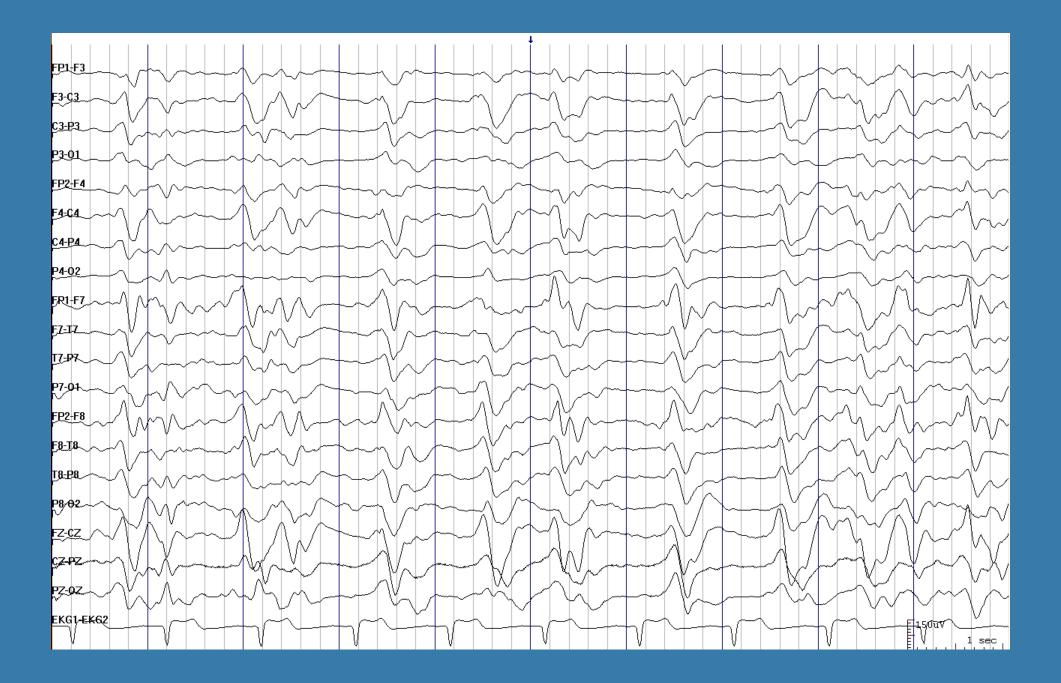

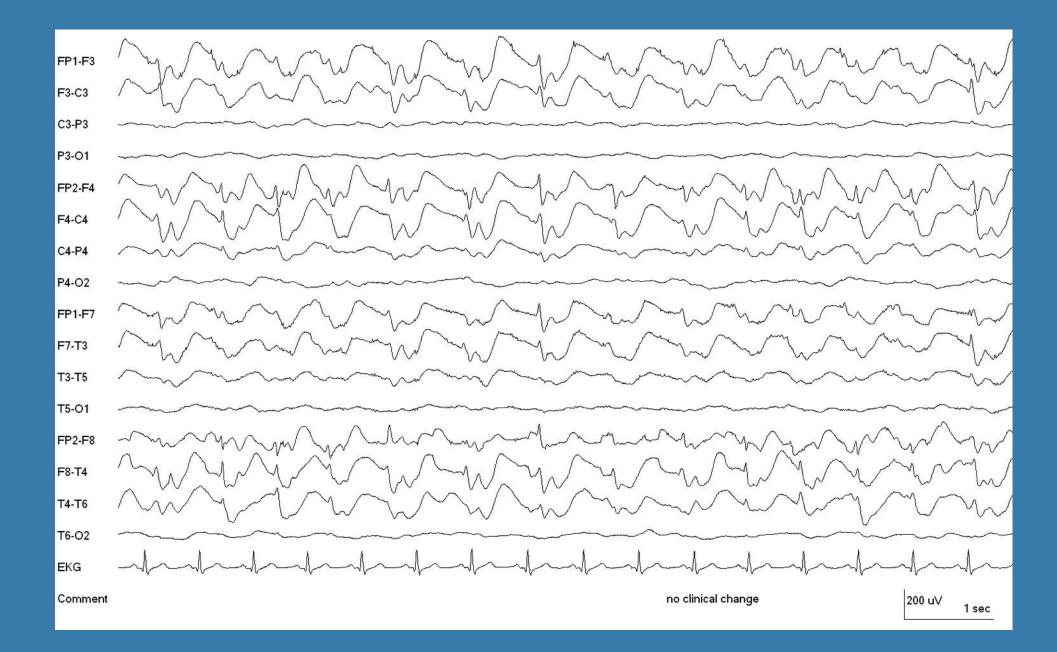

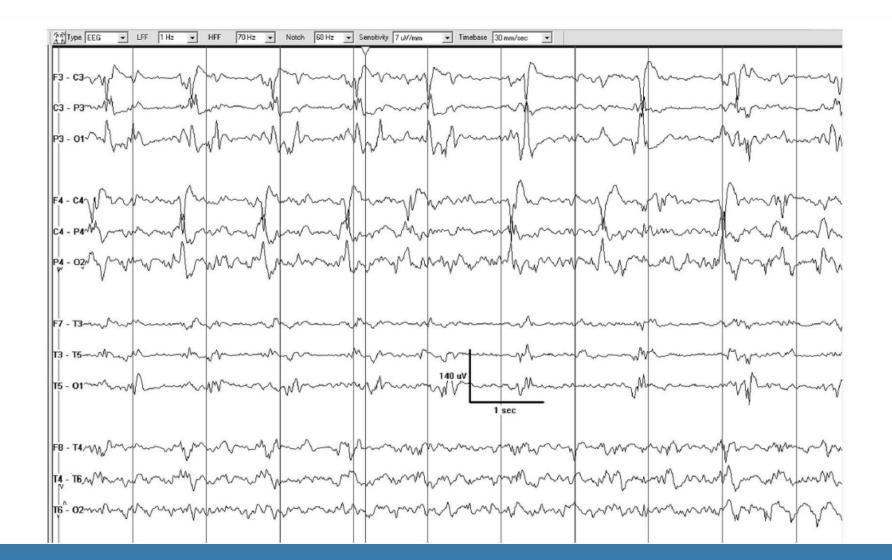

### American Clinical Neurophysiology Society's Standardized Critical Care EEG Terminology: 2021 Version

### New main term: Unilateral independent

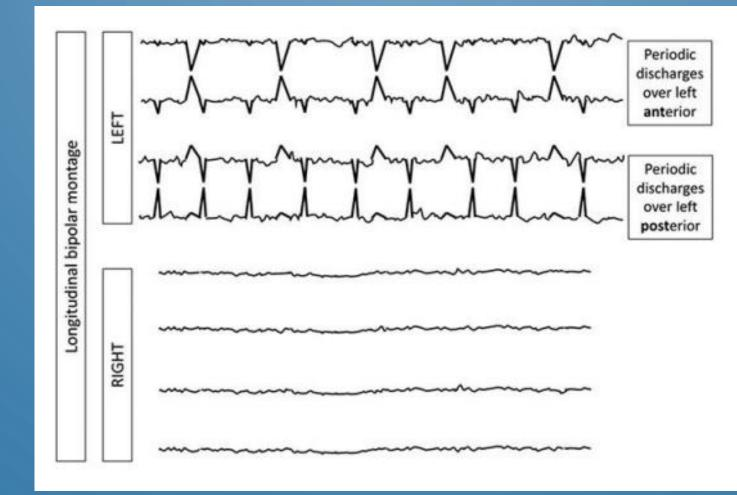

## **ICTAL-INTERICTAL CONTINUUM**

- Periodic or rhythmic patterns that do not meet criteria for a definite electographic seizure (frequency too slow or lack evolution)
- Significance of these patterns is not fully known, but they represent possible seizure patterns

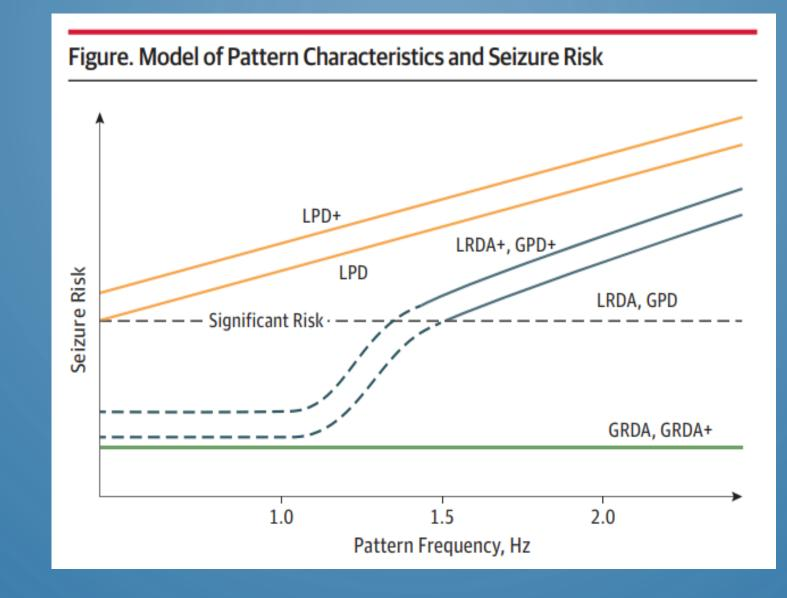

Rodriguez Ruiz et al., JAMA Neurology, 2017

### **GPDS WITH TRIPHASIC MORPHOLOGY**

- Formerly called Triphasic Waves (TPW)
- Three phases (negative-positive-negative)
  - N1 smallest sometimes absent, P1 largest
  - Usually 100 to 300 μV, occurring ~1-2/sec
  - Usually frontally predominant
  - Can have anterior-posterior lag (~200 msec)
- Typically associated with toxic or metabolic encephalopathy (hepatic, renal, etc.)
- Can attenuate with treatment, even when not ictal

### **PERIODIC DISCHARGE ASSOCIATIONS**

	LPDs	GPDs	Long interval GPDs
Interval duration	0.5-4 sec	0.5-4 sec	4-30 sec
Seizure association	Common	Rare*	Rare
Etiology	Varied (vascular, CNS infection, anoxia)	Metabolic; anoxia; toxic (cefepime, lithium, iphosphamide, etc); CJD; NCSE	SSPE; toxic; anoxia

adapted from Brenner and Schaul, 1990

### GPDs (with triphasic morphology) in CJD

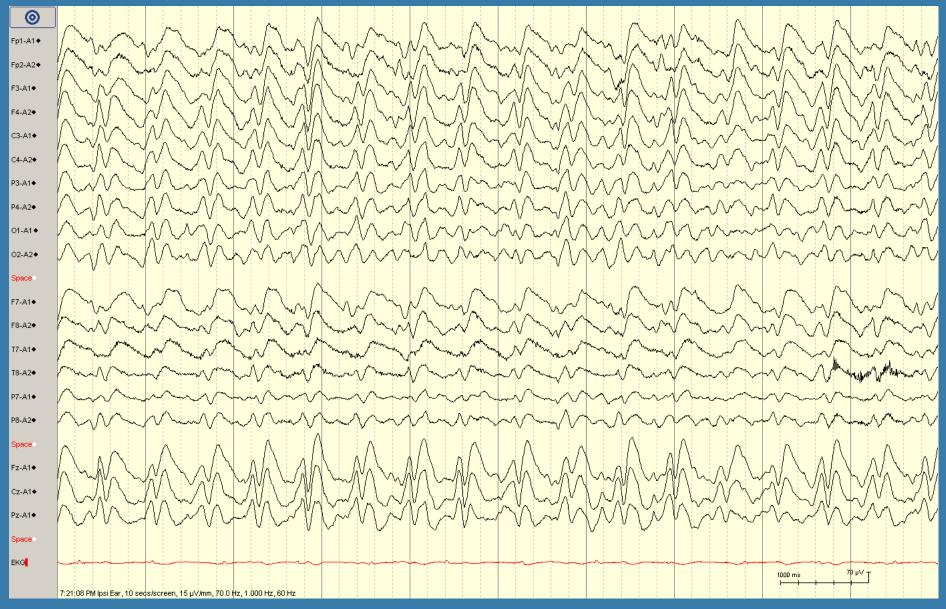

### Long interval GPDs in SSPE

LIAR TRANSPORT FOR THE FORT A LIAR TRANSPORT FOR A CARL AND A DATA TRANSPORT FOR THE TRANSPORT FOR THE TRANSPORT

					Λ.				l l			1		
Fp1-F3♦ n	and the second	Warm	harmon	15.000 pt 19 19 19 19 19 19 19 19 19 19 19 19 19	m	www.minimum	warman a same	warman when	munit	- marine and	months	mannelly	m	Num
F3-C3•	water a second	Man	man Manana	munimpup	un M	aphrena more work	vummenny hu	marry My Mar	mwm /m	www.warnewww	marker reading and with	monord	human	where
C3-P3• 4	ummenter/	Mumm	4	muranthypian	mmy	»~»เร <sub>ียง</sub> ะ่าง <sub>างจ</sub> ะสะสมจุบุรียา)	www.www.www.	manung Whenderstore	mmith	mallon provision and	www.www.www.www.www.www.www.www.	mark	mumming	Vinne
P3-01♦ N	minimum	manne	manna	han mar have have have	myn	www.www.www.	more and an and a second	www.www.lipe.com/wyran	ann M	-	- Marina Marina	mm	mound	human
Fp2-F4	monormany	-	W. mun	****	m	month	m	mun	mmy	www.	m	mmy ,	man man and	with
F4-C4◆	manum	Munum	mam	munimum	mana Man	inantionstates	manym	mountary	www.	manne	a marine marine	minim	moning	MAMA
C4-P4	mannum	Komm	numum	Normal Market Market	many	on the second second second	warm ward was	,	www.	monum	an a	mmm	manny	version
P4-02● V	mornin	Mumm	www.manipunting	when the way	water and	annual war	manyman	n-warden and	mount	mannaman	www.www.	unnum	monorman	human
Fp1-F7 •	antronomic	Auroman	wanner	Annal Warder and and an and an and an and an and an	many An	m Manna	monthly	Munityma	man	manywywa	and have a hora	mm	how when	mm
F7-T3•	and the second	himmen	manghaman	mumalin	muntur	and a second and a second	monthermore	man	www.Wrm	and the second second	and when a show a show	mound	-	Mun
													mar marine M	
T5-01♦ 🛛	musium	Lumm	may mentioned	month	mm	www.	-	may we array	munt	and the second	- Martha Martin	montes	mummun	Mylinn
Fp2-F8•	water for the set	Annon	Man	programmer and a second	omm how	monthema	minimum	manny	manny/N	muniphist	www./hu	annall	mmm	Num
F8-T4•	ware ward	Jummun	V	maner	min	manufiliparista	mannew	man when when	mit	manageneration	warner and and	mont	manyour	www.ma
T4-T6◆ k	www.www.	monorm	partition and	marken warmen	mun	and an and the second of the second of the second	www.www.www.weilvinViere	and the second	month and	an man	man	montant	moundant	yhum.
T6-O2◆ 🗸	wanner		mmmmm	a general Plansan and	man man man	man man	Mary Mary Mary	mannessim	mm	man warm	www.	www.www.www.	mann	Marian
Fz-Cz♦ ¥	www.wan	min	m	NINE WORLD MANAGER	m	mymm	m. mana		man M	mon	minin	mmmn (	mmmmm	www.
Cz-Pz◆ A	warder	Munum	manne	Reversion when	mm	any many many	mmmmm	way with with a same	mm M	mound	mannanan	monum	Law Marine Ma	vor
EKG-LE		-	╍╃╌╼╊╍╍┲┨┙	<del>┈╋╍╺╋╍╍</del> ┪	└╌╌┪┎╌╴┨┍╌╴	<del>┢╍┣╌┫╌</del> ┥	$\$	╺╍╢		<u></u> ∳∳∳		╌╍╂╍╾┾╊╾╼┥	┞╍┹╍╋╌╋╼	-
	10:54:35 AM/lbl	nntg, 10 mm/sec, 1	µµ∨/mm 70:0.Hz	, 1.000;Hz; Notch C	ant a para a pa									iii]

### CEFEPIME

- Widely used 4<sup>th</sup> generation cephalosporin
- Studies show it is a competitive inhibitor at the GABA-A receptor suggesting that mechanism may be a decrease of central inhibition
- Patients with renal failure are at higher risk for central neurotoxicity
- GPD w/triphasic wave pattern. Usually resolves with cefepime discontinuation

### **GPDs in Cefepime Toxicity**

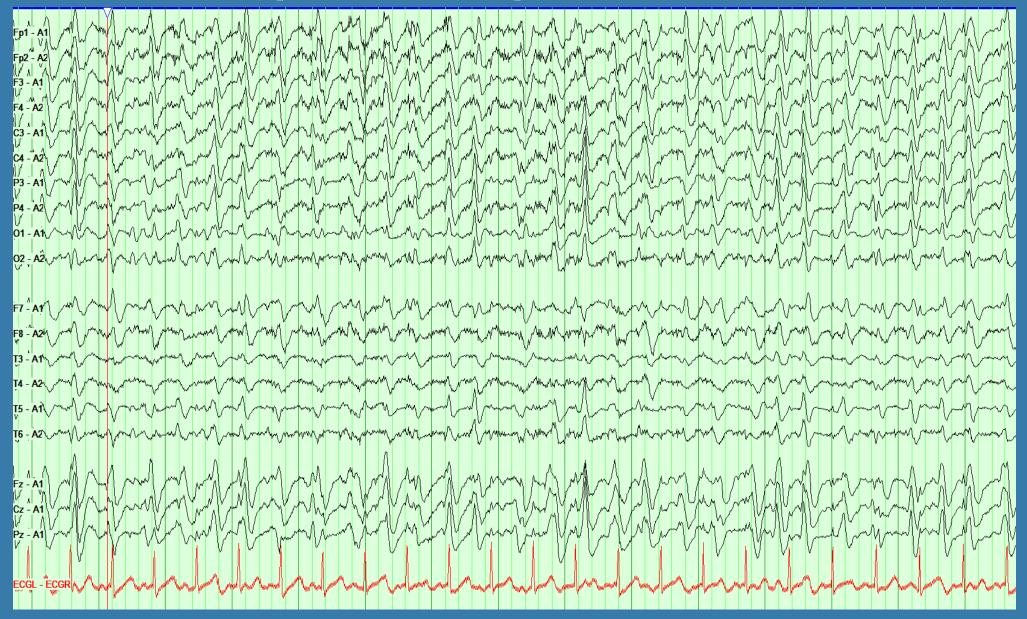

# **IPHOSPHAMIDE**

- Alkylating chemotherapy agent used in treatment of sarcomas, lymphoma, gynecological, and testicular cancers
- Mechanism of CNS toxicity not known
- EEG pattern has spectrum from generalized slowing/GRDA -> GPDs w/triphasic morphology -> GPDs on burst attenuation background
- Orofacial myoclonus has been reported

# **GPDs in Iphosphamide Toxicity**

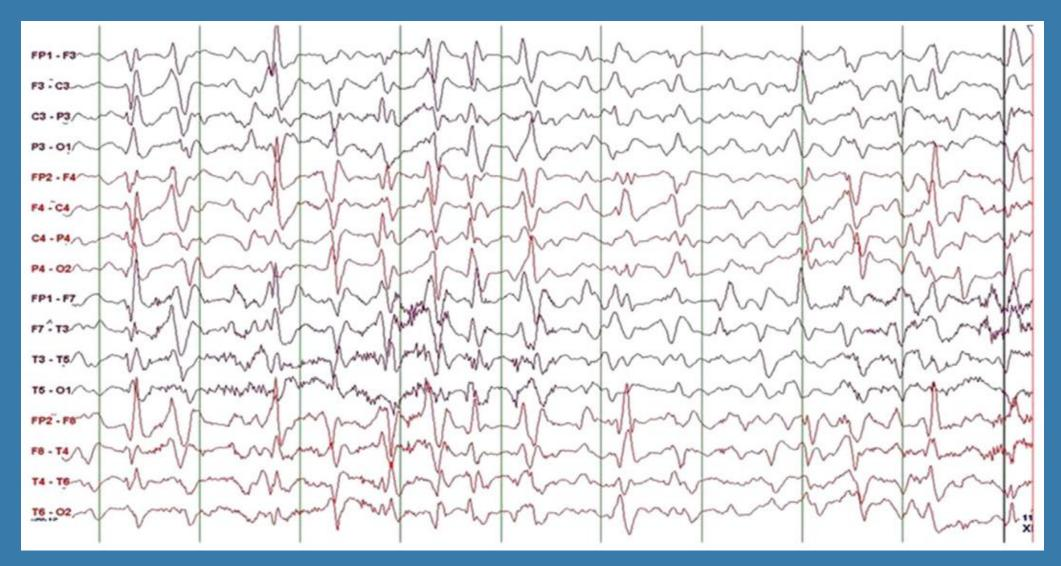

# **OVERVIEW**

- Spectrum of EEG Patterns in Encephalopathy
- Rhythmic and Periodic Discharges
- EEG Patterns in Cardiac Arrest
- EEG Patterns in Coma
- EEG in Brain Death

# **EEG IN CARDIAC ARREST**

- The EEG reader is often asked to prognosticate, but any approach to prognostication after cardiac arrest should be multimodal including parameters from clinical examination, electrophysiology, biomarkers, and imaging
- A self-fulfilling prophecy is dangerous (we may withdraw care based on <u>perception</u> of poor prognosis, leading to poor prognosis)

De Georgia and Raad, Continuum, 2012

# **EEG POST CARDIAC ARREST**

- cEEG monitoring has become standard to detect and treat NCS
- Sedation, paralytics, and hypothermia all affect EEG background
- Significance of EEG background pattern is highly dependent on the time window after arrest

# **EEG PATTERNS POST CARDIAC ARREST**

- Continuous background (pattern A) indicates a high probability of good recovery if seen within 12-24 hours after cardiac arrest
- GPDs (pattern B) no predictive value and based on a large recent trial, no benefit was seen to intensive treatment with ASMs, but more reliable predictor of poor outcome if seen on a flat background (pattern C)

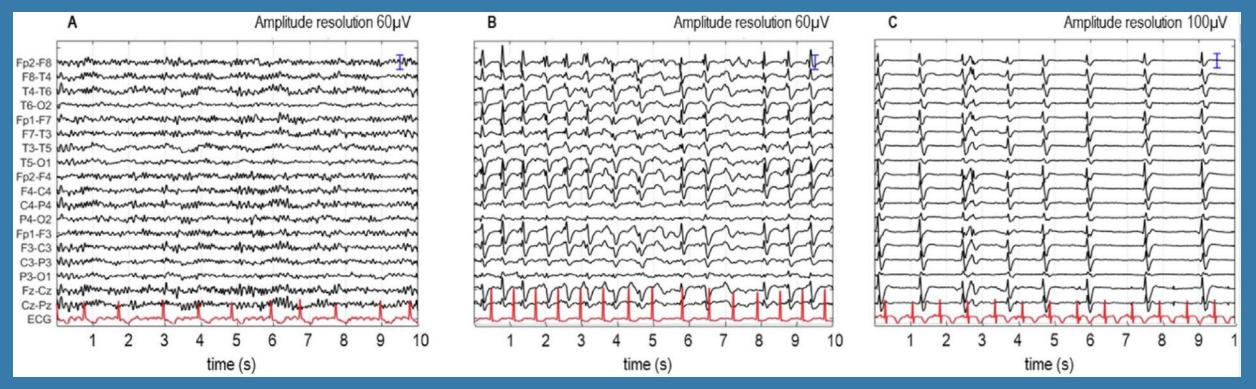

Hoedemaekers et al, Resusitation, 2023; Ruijter et al., NEJM 2022

### **EEG PATTERNS POST CARDIAC ARREST**

- Burst suppression with epileptiform bursts, burst suppression with identical bursts (patterns D, E) are predictors of poor outcome irrespective of timing
- Generalized suppressed EEG (pattern F) is a predictor of poor outcome if persists after rewarming

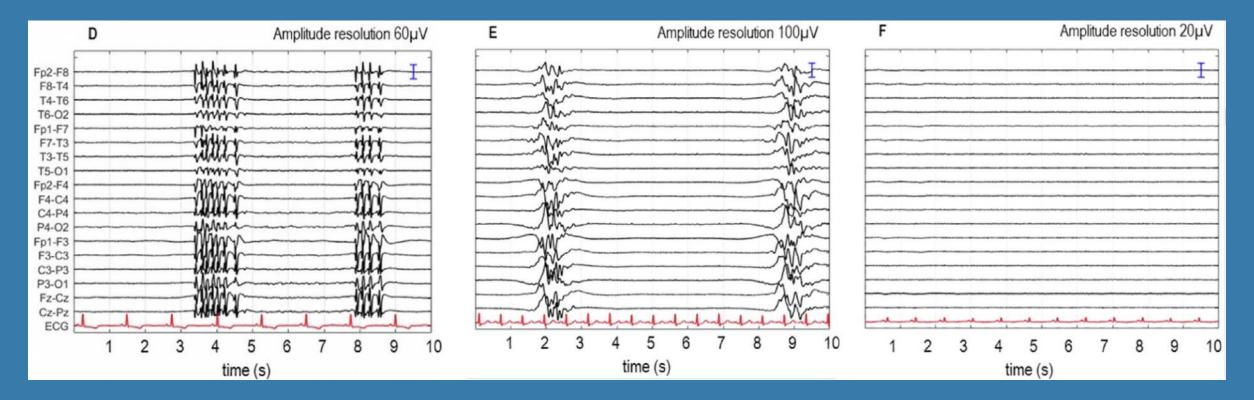

Hoedemaekers et al, Resusitation, 2023

# PO

# **POST-ANOXIC MYOCLONUS**

Post-anoxic myoclonus

Repeated motor manifestations in a comatose patient beginning within 24 hours or anoxic injury and may be accompanied EEG findings of generalized polyspikes, spikes or sharp waves that are time-locked with clinical myoclonus.

• Lance-Adams syndrome

Action myoclonus after awakening from anoxic injury

# **EEG PATTERNS IN POST-ANOXIC MYOCLONUS**

 Prospective study of comatose patients treated after cardiac arrest: 16% had early myoclonus

 Majority of these patients had burst suppression background with generalized polyspikes and none survived with favorable neurological outcome

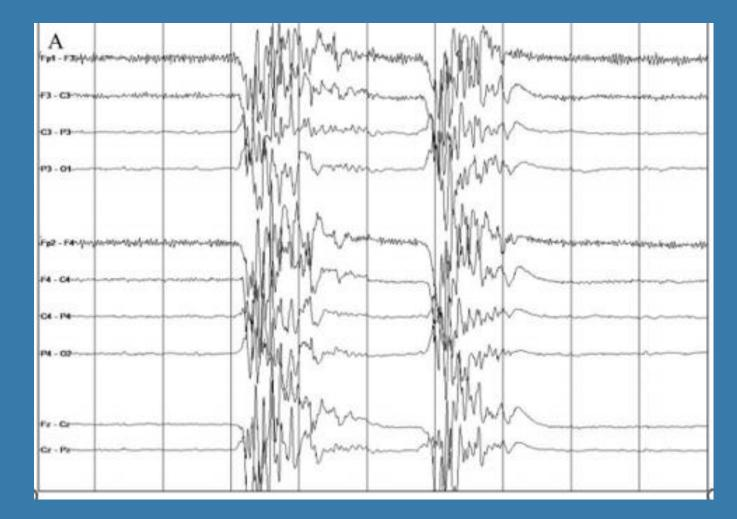

Elmer et al., Annal Neurol. 2016

# **EEG PATTERNS IN POST-ANOXIC MYOCLONUS**

 Small proportion of patients had continuous low-amplitude EEG background with narrow polyspikes

 Half of these cases survived with good neurological outcome

 Proposed that this pattern may evolve into Lance-Adams syndrome

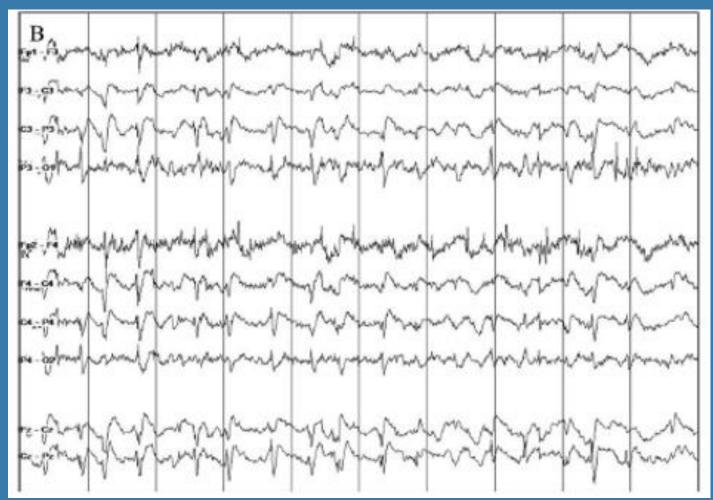

Elmer et al., Annal Neurol. 2016

# LANCE-ADAMS SYNDROME

- Myoclonic jerks (epileptic or non-epileptic) in a non-comatose cardiac arrest patient (often stimulus/action induced)
- Patients awaken and have a GOOD prognosis
- Treatment of non-epileptic myoclonus is still anticonvulsants

# **OVERVIEW**

- Spectrum of EEG Patterns in Encephalopathy
- Rhythmic and Periodic Discharges
- EEG Patterns in Cardiac Arrest
- EEG Patterns in Coma
- EEG in Brain Death

# **EEG CAN BE NORMAL IN COMA**

 May suggest brainstem process (e.g., locked-in syndrome) or psychogenic coma

- EEG evaluates cortical function and thalamocortical synchrony/integrity not brainstem function
- Conversely, a flat EEG may occur with intact brainstem (cortical injury, drugs, etc.)

 $F_3-C_3$   $M_{M}$ 

 $C_4 - P_4$ 

P<sub>4</sub>-O<sub>2</sub> where three days ago

### **ALPHA COMA**

- Would be more appropriate to say "widespread alpha activity in coma"
  - "resulting from acute diffuse brain anoxia"
  - "resulting from toxic-metabolic causes"

• Lack of EEG reactivity and etiology are most important, rather than the "diagnosis" of alpha coma

# **BETA AND SPINDLE COMA**

- Coma with EEG pattern of widespread beta or spindle activity is often drug-induced, but similar to alpha coma may also be seen in metabolic, post-traumatic, or post-anoxic encephalopathy
- Spindle coma pattern is seen frequently in ICU patients in anesthetic-induce coma
- Prognosis varies depending on the etiology

	Fp1-F7
1	Fp1-F7 แปละพปละสารารสองสารสารสารสารสารสารสารสารสารสารสารสารสารส
2	F7-T3 ֈՠ՟ՠՠֈ՟՟ՠՠֈ՟՟ֈՠՠՠՠՠֈՠֈՠֈՠՠՠՠՠՠՠՠՠՠՠՠՠՠ
3	www.www.www.www.www.www.www.www.www.ww
4	and the second and th
5	
6	F8-T4 When when the week of the second of th
7	where the and the second of
8	T6-02 หม่นหนุณภาพการแกลงการและการและการสมบัตรณ์ที่สุดสมบัตรณ์และการและการและการและการสมบัตรณ์สุดสมบัตรณ์สุดสมบัตรณ์กา E-1.52
9	Fp1-F3 พ.ศ. พ.ศ. พ.ศ. พ.ศ. พ.ศ. พ.ศ. พ.ศ. พ.ศ.
10	File Contraction of the second
11	Really and a second of the second of the second second and the second seco
12	
13	FREETANDAMINE AND
14	winning with a substantial and the provide the second of the
15	CAPA WWW.www.www.www.www.www.www.www.www.www
16	HTTO A MARCENER AND
17	and the second of the
18	x8x2
м	

#### Husain et al., J Clin Neurophys, 2006

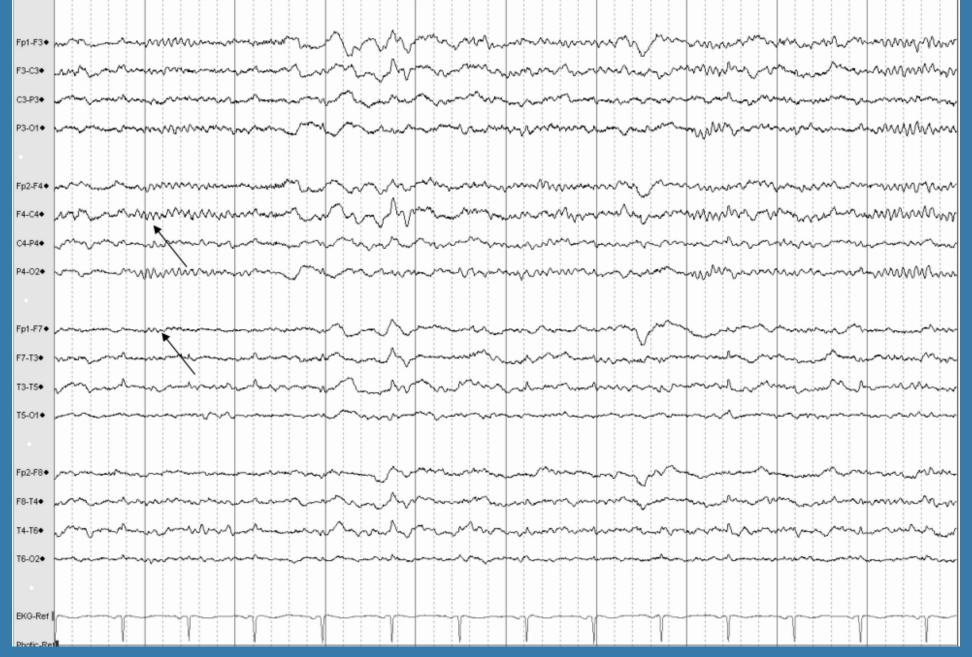

Husain et al., J Clin Neurophys, 2006

# **OVERVIEW**

- Spectrum of EEG Patterns in Encephalopathy
- Rhythmic and Periodic Discharges
- EEG Patterns in Cardiac Arrest
- EEG Patterns in Coma
- EEG in Brain Death

# **BRAIN DEATH VS. ECI/ECS**

#### • Brain Death

- Clinical diagnosis requires examination
- Diagnosis can be supported by functional studies (TCD, angiogram, EEG) but not necessarily by structural studies (CT, MRI)

#### • Electrocerebral Inactivity/Silence (ECI/ECS)

- "absence over all regions of the head of identifiable electrical activity of cerebral origin, whether spontaneous or induced by physiological stimuli and pharmacological agents"
- suggests the absence of recordable cortical activity
- MAY be "cortical death" but is NOT "brain death"

# **ECI – ACNS GUIDELINES**

Interelectrode distances ≥ 10 cm
 Typical 10-20 system – distances are 6-6.5 cm – so double distance would work

 Sensitivity must be increased from 7 µV/mm to at least 2 µV/mm for at least 30 minutes of the recording, with inclusion of appropriate calibrations

# **ECI – ACNS GUIDELINES**

- Filter settings should be appropriate for assessment of ECS
  - HFF no less than 30 Hz
  - LFF no more than 1 Hz  $\,$
  - 60 Hz notch is okay
- Additional monitoring techniques should be employed when necessary
  - EKG artifact is common MUST HAVE EKG
  - Respiration should be marked or monitored
  - Give paralytics if needed to eliminate EMG artifact
  - If artifact cannot be sufficiently eliminated, and there is still question of true cerebral activity, ECS cannot be diagnosed

#### ARTIFACT ASSOCIATED WITH CARDIAC ARRHYTHMIA

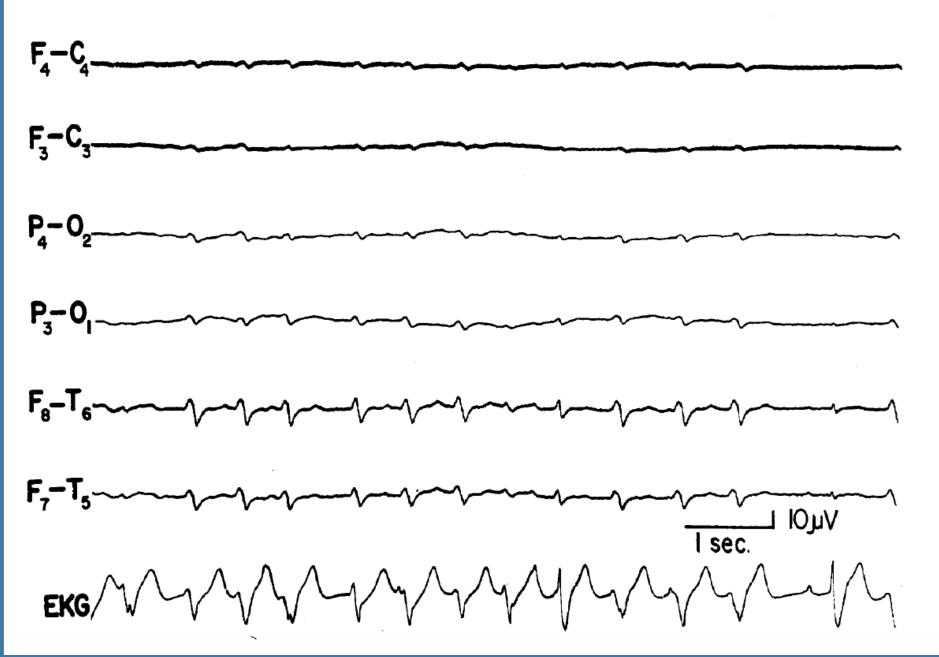

# **ECS – ACNS GUIDELINES**

 There should be no EEG reactivity to intense somatosensory, auditory, or visual stimuli

Recording should only be made by a qualified technologist

A repeat EEG should be performed if there is doubt

# CAUTIONS

- Up to 20% of clinically brain dead patients can demonstrate cerebral activity on EEG
- EEG should not be used as the only confirmatory test for brain death
- Be aware of artifact
- Be aware of all confounding factors (medications, hypothermia, cardiovascular shock, electrolyte disturbance, etc.)
- Be careful with low voltage EEGs, can still be normal
- Criteria are slightly modified for children, especially those under 2 months of age (multiple physiological measures should be included, including eye movements, EMG, respiratory, and EKG)